External oblique



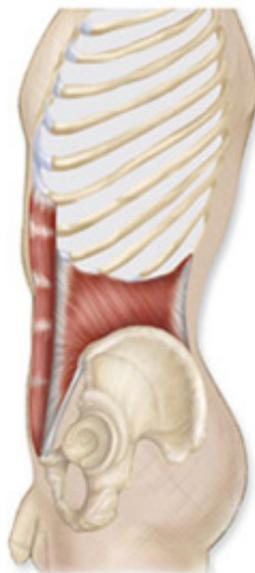

Internal oblique and rectus abdominis



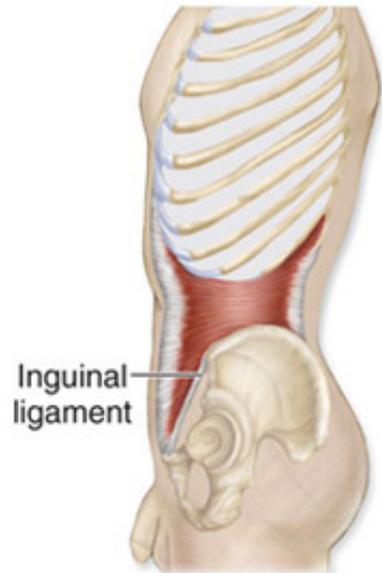

Inguinal ligament

Transversus abdominis